

[Back to Search Results](#)


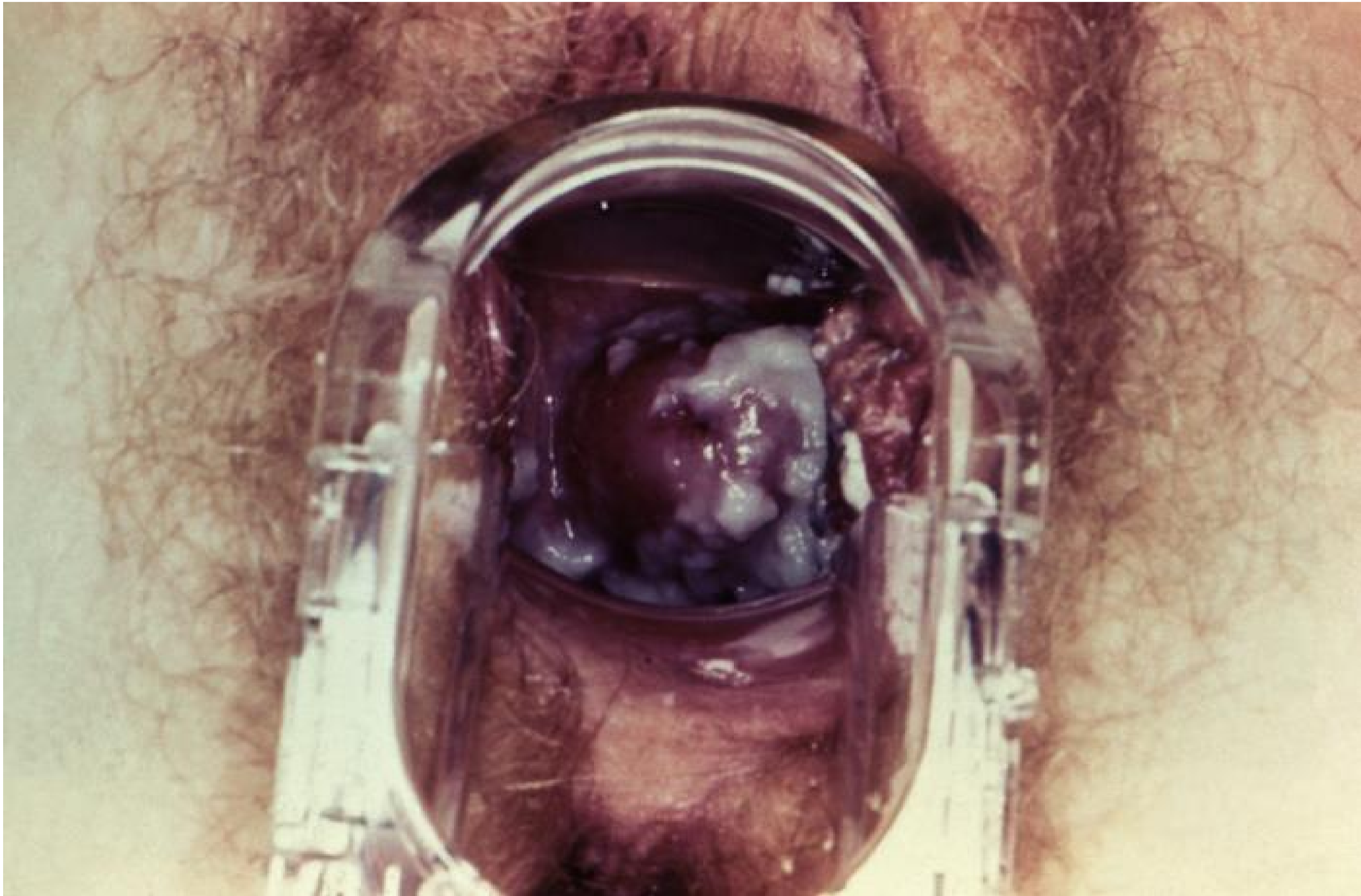

ID#:	16703
Description:	<p>Caption: This was an interior view of the vaginal canal of a female patient, who had presented to a clinical setting with a vaginal infection involving the cervix, known as candidiasis, or moniliasis, which had been caused by the fungal organism, <i>Candida albicans</i>. Note the purulent discharge that had surrounded the cervix, and the cervical os.</p>
High Resolution:	Click here for hi-resolution image (18.35 MB)
Content Providers(s):	CDC/ Dr. N.J. Fiumara; Dr. Gavin Hart
Creation Date:	1976
Photo Credit:	
Links:	

Categories:

CDC Organization

↳

MeSH

↳ Diseases

↳ ↳ Bacterial Infections and Mycoses

↳ ↳ ↳ Mycoses

↳ ↳ ↳ Candidiasis

↳ ↳ ↳ Candidiasis, Vulvovaginal

↳ ↳ Female Genital Diseases and Pregnancy Complications

↳ ↳ Genital Diseases, Female

↳ ↳ Vaginal Diseases

↳ ↳ ↳ Candidiasis, Vulvovaginal

↳ ↳ Vulvar Diseases

↳ ↳ Candidiasis, Vulvovaginal

↳ Organisms

↳ Fungi

↳ ↳ Mitosporic Fungi

↳ ↳ Candida

↳ ↳ Candida albicans

↳ Yeasts

↳ ↳ Candida

↳ ↳ Candida albicans

Copyright Restrictions:

None - This image is in the public domain and thus free of any copyright restrictions.

Add to My Pictures

[Back to Search Results](#)